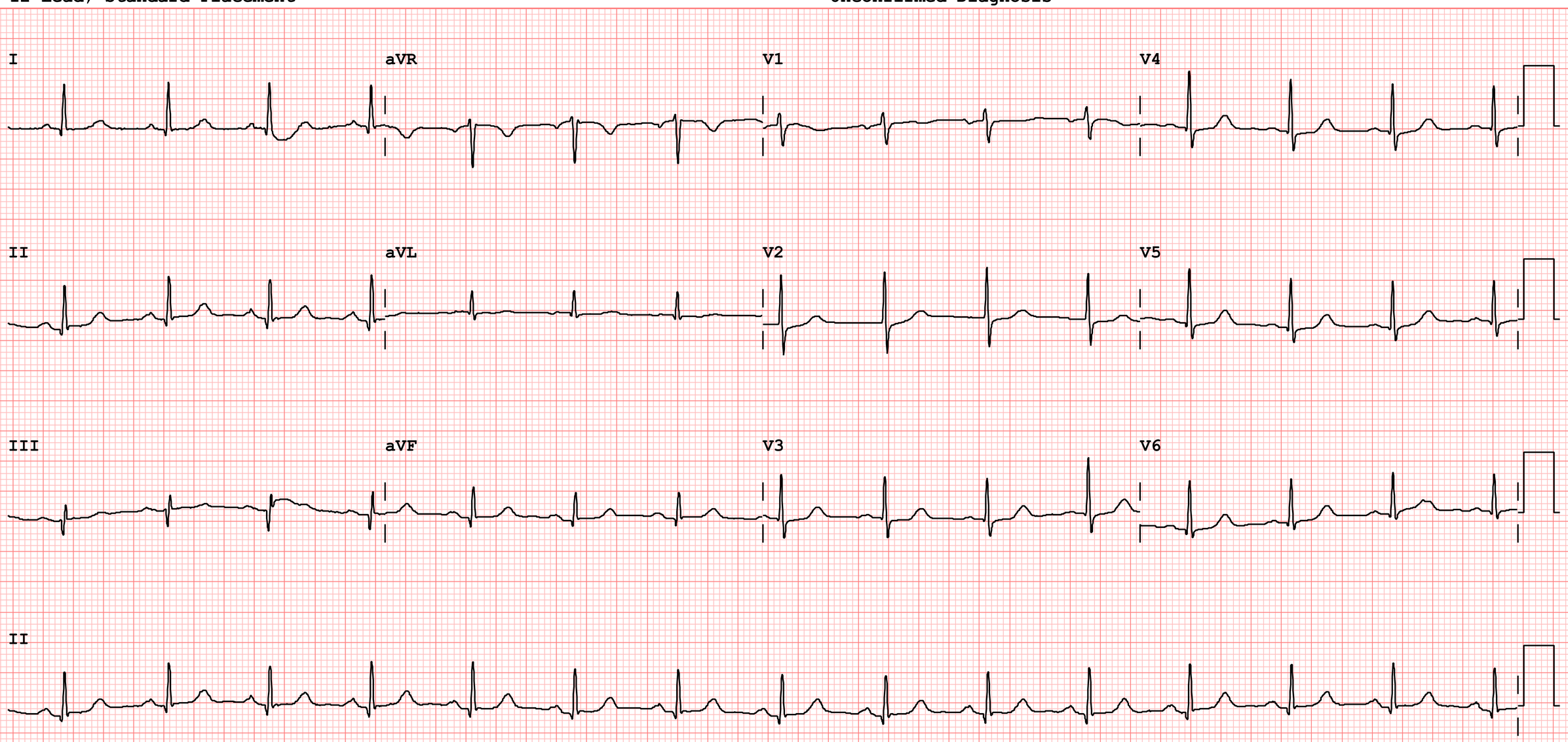
RAPAKA RAMANARSAMMA 09/03/2024 13:29:19

62 Years Female SRINIVASA HEART CENTRE,HNK,WGL.

Rate	88	. SINUS RHYTHM	normal P axis, V-rate 50- 99
RR	682	. ABNORMAL R-WAVE PROGRESSION, EARLY TRANSITION	QRS area>0 in V2
PR	150		
QRSD	78		
QT	346		
QTcB	419		
QTcF	393		
--AXIS--			
P	64		
QRS	37		
T	56		

- OTHERWISE NORMAL ECG -

12 Lead; Standard Placement Unconfirmed Diagnosis



Device: Speed: 25 mm/sec Limb: 10 mm/mV Chest: 10.0 mm/mV F 60~ 0.15-150 Hz 100B CL P?